## 3-Unit Bridge Restorations

### 3-UNIT BRIDGE PREPARATION

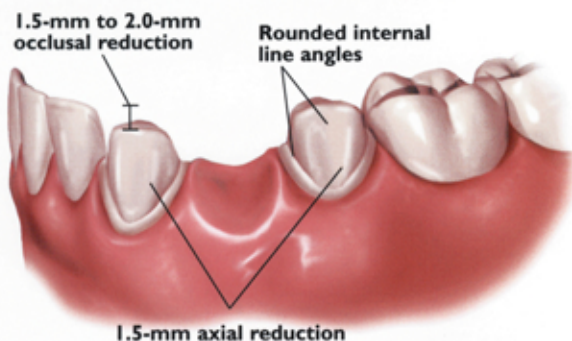

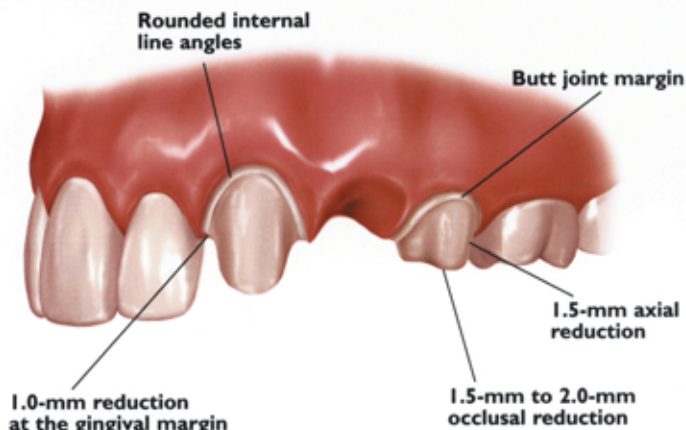

## Full-Coverage Restorations

### POSTERIOR CROWN PREPARATION

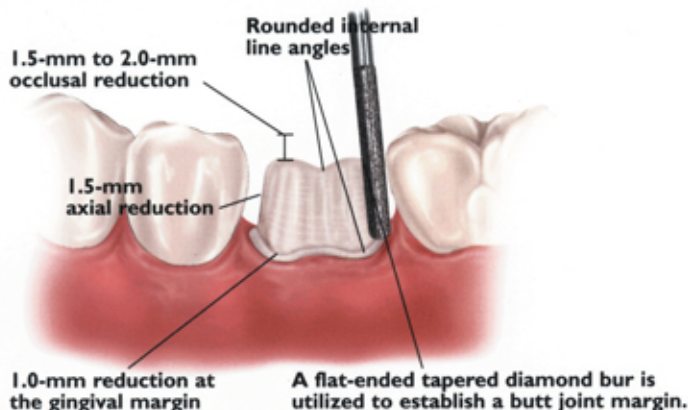

### CONVENTIONAL CEMENTATION PREPARATION



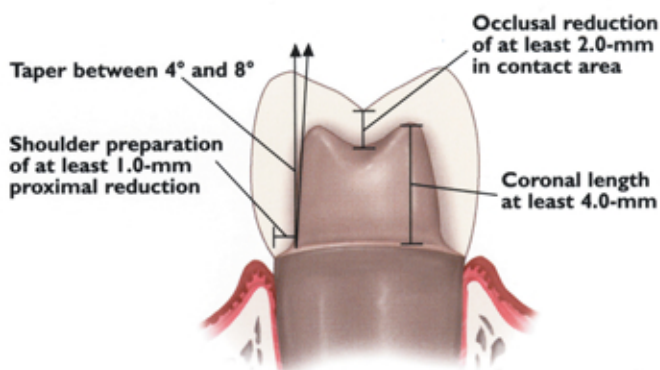

## Inlays/Onlays

### INLAY PREPARATION



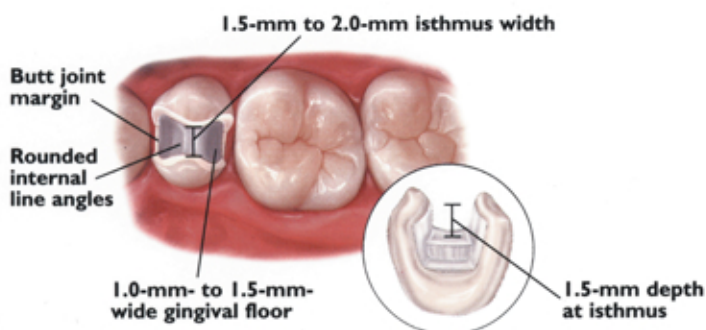

### ONLAY PREPARATION

